**Picture No. 2: Improvement in the treatment of atopic dermatitis, using  
Bethasone 0.12% foam**

**Patient No. 1, Atopic Dermatitis (Posterior part of the knee);  
Betamethasone 0.12%**



**Patient No. 2, Atopic Dermatitis (Arms); Betamethasone 0.12%**

Figure 1

**Picture No. 1: Improvement in the treatment of psoriasis, using Bethasone 0.12% foam**

Patient No. 4, Psoriasis (Elbow)  
Betamethasone 0.12%

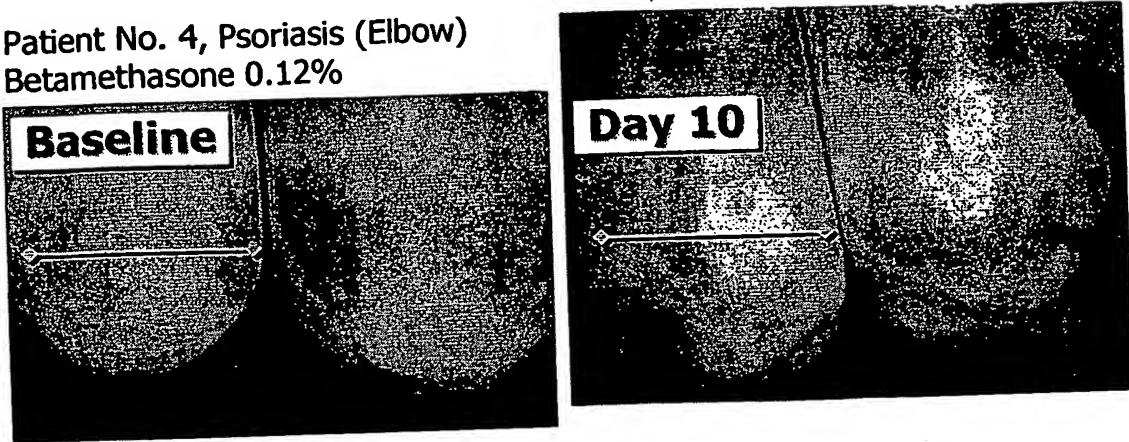

Figure 2